Pineal and cortical melatonin receptors MT₁ and MT₂ are decreased in Alzheimer's disease

P. Brunner,^a N. Sözer-Topcular,^a R. Jockers,^{b-e} R. Ravid,^f D. Angeloni,^g F. Fraschini,^h A. Eckert,^a F. Müller-Spahn,^a E. Savaskan^a

^aPsychiatric University Clinics, Basel, Switzerland; ^bInstitut Cochin, Department of Cell Biology, Paris, France; ^cInserm, Paris, France; ^dCNRS, Paris, France; ^eUniversité Paris Descartes, Faculté de Médecine René Descartes, Paris, France; ^fNetherlands Brain Bank, Amsterdam, The Netherlands; ^eScuola Superiore S. Anna, Pisa, Italy; ^hDepartment of Pharmacology, University of Milan, Milan, Italy

©2006, European Journal of Histochemistry

The pineal hormone melatonin is involved in physiological transduction of temporal information from the light dark cycle to circadian and seasonal behavioural rhythms, as well as possessing neuroprotective properties. Melatonin and its receptors MT₁ and MT₂, which belong to the family of G protein-coupled receptors, are impaired in Alzheimer's disease (AD) with severe consequences to neuropathology and clinical symptoms. The present data provides the first immunohistochemical evidence for the cellular localization of the both melatonin receptors in the human pineal gland and occipital cortex, and demonstrates their alterations in AD. We localized MT₁ and MT₂ in the pineal gland and occipital cortex of 7 elderly controls and 11 AD patients using immunohistochemistry with peroxidase-staining. In the pineal gland both MT₁ and MT₂ were localized to pinealocytes, whereas in the cortex both receptors were expressed in some pyramidal and non-pyramidal cells. In patients with AD, parallel to degenerative tissue changes, there was an overall decrease in the intensity of receptors in both brain regions. In line with our previous findings, melatonin receptor expression in AD is impaired in two additional brain areas, and may contribute to disease pathology.

Key words: melatonin receptors; MT_1 ; MT_2 ; pineal gland, cortex; human; Alzheimer's disease.

Correspondence: Egemen Savaskan, Lecturer and Senior Physician Division of Psychiatry Research and Psychogeriatric Medicine Psychiatric University Hospital Minervastrasse 145 8032 Zurich, Switzerland Tel: +41 44 389 14 11.

Fax: +41 44 389 14 14. E-mail: egemen.savaskan@bli.unizh.ch or egemen.savaskan@puk.zh.ch

Paper accepted on November 15, 2006

European Journal of Histochemistry 2006; vol. 50 issue 4 (October-December):311-316

he pineal hormone melatonin, secreted in a diurnal pattern during darkness, provides a circadian and seasonal signal to the organism in vertebrates (Reiter 1993; Savaskan 2002). Light signals to the retina are transduced via the retinohypothalamic pathway to the suprachiasmatic nucleus (SCN) of the hypothalamus which drives the synthesis of melatonin in the pineal gland as a hormonal message encoding the duration of darkness (Stehle et al., 2003). Apart from the pineal gland, melatonin is synthesized as well in the retina, gut and Harderian gland, and its synthesis in these organs also shows a daily rhythm. The pineal gland seems to be the main source of melatonin contributing to peripheral plasma melatonin levels (Vanecek 1998). Besides its seasonal and circadian regulatory functions, melatonin is involved in a variety of physiological responses including vasoactive, visual, oncostatic and neuroimmunological properties (Reiter et al., 2003, 2001; Reiter 1991; Savaskan 2002), and has high antioxidative and neuroprotective effects (Pappolla et al., 2000; Reiter et al., 2003, 2001).

Melatonin acts through specific plasma membrane receptors (Ekmekcioglu 2006). To date, two G-protein coupled melatonin membrane receptors. MT₁ and MT₂, have been cloned in mammals, and the newly purified MT₃ protein belongs to the family of quinone reductases (Ekmekcioglu 2006; Nosjean et al., 2000). Whereas little is known about the MT₃-mediated effects of melatonin, MT₁ and MT₂ are involved in different physiological effects and in the antinoceptive, anxiolytic, antineophobic, and locomotor activity modulatory effects of melatonin (Uz et al., 2005). In addition to rodent tissues, where the expression patterns of both receptors have been well studied, some studies have addressed melatonin receptor expression in human CNS and found mRNA for both receptors in the cerebellum,

Table 1. Demographic and immunohistochemical data of elderly controls (C) and Alzheimer's disease (AD) patients. Pmd: post-mortem delay in minutes; BS: Braak staging (BS); ApoE: apolipoprotein E allele differentiation. NBB: Netherlands Brain Bank autopsy numbers. OC: Occipital cortex; PG: Pineal gland. F: female, M: male.

Case (NBB)	Age	Gender	pmd	BS	АроЕ	OC:		PG:	
						MT1	MT2	MT1	MT2
C: 1.02-008	62	М	418	0	3/3	+	++	+++	+++
2.03-033	61	F	410	0	3/2	+++	+++	+++	+++
3. 02-024	75	F	330	1	4/2	++	++	+++	++
4. 02-087	71	М	460	1	3/3	+++	+++	+++	+++
5. 01-104	77	F	330	1	4/3	+++	+++	+++	+++
6.03-006	91	F	320	3	3/2	+++	+++	+++	++
7. 03-002	51	M	464	0	3/3	++	++	++	++
AD: 1.01-095	81	F	330	6	4/4	+	+	++	+
2.02-002	92	М	210	4	3/3	-	-	++	++
3. 02-061	76	F	645	5	4/4	+	+		++
4. 01-125	77	F	510	6	4/4	++	++	++	++
5. 02-021	64	F	220	6	4/3	++	++	++	++
6.01-124	86	F	320	6	4/4	+	++	+	+
7. 01-141	69	F	420	5	4/2	++	++	++	++
8. 02-047	83	F	427	5	4/3	+	+	+	+
9. 02-085	79	F	255	5	3/3	+	+	++	+
10. 01-129	91	F	220	6	3/3	+	+	++	+

Staining intensities of the MT1 and MT2 immunoreactivities: (-): no immunopositive cellular structures; (+): slight, single immunopositive cellular structures; (++): moderate, at least more than 5 immunopositive cellular structures on each section; (+++): high immunoreactivity, almost all cells are immunoreactive on each section (in OC in the layers II-V, in PG pinealocytes).

hippocampus, cortex, thalamus and retina (Al-Ghoul et al., 1998; Mazzucchelli et al., 1999; Reppert et al., 1995). Using immunohistochemistry, we have previously shown the cellular localisation of MT_1 and MT_2 in the human hippocampus. retina and in cerebrovascular tissues (Savaskan et al., 2005, 2002a, b, 2001). The expression patterns of both receptors were found to be differentially altered in patients with Alzheimer's disease (AD), a progressively disabling neurodegenerative disorder that is the major cause of dementia in the elderly population. Nocturnal melatonin levels are selectively decreased in AD patients and AD-related sleep-wake cycle disturbances are associated with melatonin secretion rhythm disorders (Pappolla et al., 2000; Swaab 2003; Wu & Swaab 2005).

Although the distribution of melatonin receptors have been well studied in rodent brain, detailed mapping of the receptors is still missing in humans. Therefore the aim of the present study was to provide immunohistochemical evidence for the cellular distribution of both melatonin receptors MT_1 and MT_2 in the pineal gland and the occipital cortex of elderly controls and AD patients. Since both brain regions are heavily affected during the disease pathology, the results may provide additional clues for the involvement of melatonin system in aging and neurodegeneration.

Materials and Methods

Human Tissue

Occipital cortex and pineal gland of 7 elderly control cases without neurological or psychiatric disorders (4 female and 3 male; mean age: 69.7±4.9; mean post-mortem delay: 390.3±23.7 minutes) and 10 patients with AD (9 female and 1 male; mean age: 79.8± 2.8; mean post-mortem delay: 355.70±45.56 minutes) were included in the study. The demographic data of the cases is demonstrated in Table 1. Heart failure or pneumonia was the cause of death in all subjects. Paraffin-embedded and paraformaldehyde-fixed tissue samples were kindly provided by the Netherlands Brain Bank. Sample collection was according to ethics committee criteria and the Declaration of Helsinki in 1975. The diagnosis of AD was performed according to the NINCDS-ADRDA criteria (McKhann et al., 1984) and confirmed by post-mortem neuropathological examination. For the staging of the various pathological hallmarks of AD the neuropathological Braak staging (Braak&Braak 1991), and, as a major risk factor for sporadic AD, apolipoprotein E (ApoE) allele frequency were determined for each case. Braak stages 4-6 show advanced neuropathological changes and correspond to AD. The predominant ApoE alleles were 4/4 and 4/3 in AD cases, and 3/3 and 3/2 in control cases. Consecutive, coronal, 12 μ m-thick, serial tissue sections were used for the immunohistochemical staining. Every tenth section in each series was included in the study and at least ten sections were used for the staining procedure.

Immunohistochemistry

The observed antigens, MT1 and MT2, were visualized by peroxidase staining using the peroxidase substrate 3-amino-9-ethylcarbazole. The staining method has been previously reported in detail (Savaskan et al., 2005, 2004, 2002a, b, 2001). The experimentally determined optimum concentration for the primary antibodies was 1:150 both for MT1 and MT2. The concentration of the secondary antibody was 1:100. The samples were counterstained with Mayer's hemalum. The experiments were performed in duplicate. Adjacent sections to MT1- or MT₂-stained tissue samples were stained simultaneously to serve as control samples, using the same procedure with the exception that primary antibodies were omitted. All sections were assessed for localization and intensity of specific immunoreactivity on a semiquantitative scale of +/+++ by two blind observers using a Zeiss Axiolab microscope.

Results

Pineal gland

The predominant cells of the pineal gland, the pinealocytes, which produce melatonin, were immunoreactive for both MT1 and MT2 (Figure 1 A, C, F). The pineal gland was subdivided by the connective tissue septa into lobules and pinealocytes. Cells with large, light and round nuclei located within the lobules, displayed a granular, perinuclear immunoreactivity for the two antigens. MT1 and MT2 were located both in cell somata and in cellular processes compactly filling up the lobules. Immunoreactive cellular processes framed the lobular border. All controls showed high immunoreactivity for both receptors independent of age, postmortem delay, Braak staging or ApoE allele type. In some sections acervuli cerebri or calcium-containing concretions were found within the pineal parenchyma which were free of immunoreactivity.

The immunoreactivities for MT₁ and MT₂ were distinctly decreased in AD cases both in cell somata and cellular processes (Figure 1 B, D). Thus, the pineal gland showed clear changes with reduced number of pinealocytes within the lobules and a

reduced network of cellular processes displaying slight immunoreactivity. The calcification was increased in most AD cases. However, there was no AD case missing MT_1 or MT_2 immunoreactivity. The degree of the decrease in the immunoreactivities did not correlate with age, post-mortem delay, Braak staging or ApoE allele type.

Occipital cortex

Cells in the cortical layers II to V displayed MT₁ and MT2 immunoreactivity (Figure 2 A, B, D). The outermost of the six cortical layers (the molecular layer or layer I), and the deepest layer (the multiform layer or layer VI), contained no MT1 or MT2 immunoreactive cells besides a few cells of the second layer scattering into the layer I. Some pyramidal-shaped and non-pyramidal cells of layers II to V, on the other hand, showed a distinct granular, cytoplasmic and perinuclear immunoreactivity for MT₁ and MT₂ (Figure 2 A, B, D). Interestingly, not all pyramidal and non-pyramidal cells were found to express the receptors and in some sections MT_1 and MT2 immunoreactive cells formed descending cellular columns throughout several layers (Figure 2 B, D). The layers of the occipital cortex were not clearly subdivided, and pyramidal and non-pyramidal cells were mixed within different layers. Apical dendrites of the pyramidal neurons and some cellular processes were also immunoreactive for both receptors.

Similar to the pineal gland, immunoreactivities for MT_1 and MT_2 were decreased in the AD cases, both in pyramidal and non-pyramidal cells (Figure 2 C, E). In general, less cells were stained for the receptors in the AD cortex. The decreased intensity of the MT_1 or MT_2 immunoreactivities did not correlate with age, post-mortem delay, Braak staging or ApoE allele type.

Discussion

The present data provides the first immunohistochemical evidence for the cellular localizations of the two melatonin receptors MT_1 and MT_2 in the human pineal gland and occipital cortex, and demonstrates decreased expression of the receptors in AD.

The pinealocytes of the pineal gland are the production site of melatonin and, as shown in the present study, the main cells expressing both MT_1 and MT_2 . The rhythmic melatonin secretion in the pineal gland is controlled by the SCN innervating the

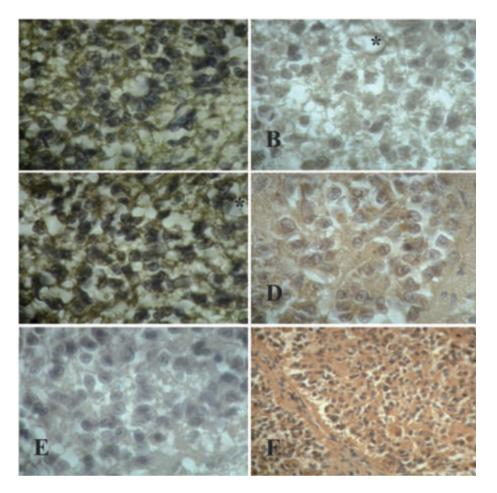

Figure 1. MT₁ and MT₂ in the pineal gland. (A) The cell somata and cellular processes of the pinealocytes are immunoreactive for MT1 (red-brown deposits) in a control case. (B) MT1 immunoreactive structures in an AD case. The density of the immunoreactivity and the cell count of the cells are distinctly decreased (star indicates calcification), (C) MT2 immunoreactive pinealocytes in a control case (star indicates calcification). Decreased MT₂ immunoreactivity in an AD case. (E) Control section stained simultaneously according to the same procedure, with the exception that the primary antibody (for MT₁) was omitted. (F) Lower magnification micrograph of the pineal gland demonstrating the lobular structure of the tissue, stained for MT₁. (A-E) Original magnification x242. (F) Original magnification x60.

gland via the dorsomedial hypothalamic nucleus, the upper thoracic intermediolateral cells columns of the spinal cord and the superior cervical ganglia (Wu&Swaab 2005). The sympathetic stimulus is crucial for pineal melatonin secretion and a circadian rhythm of β 1-adrenergic receptors has been found in human pinealocytes (Oxenkrug *et al.*, 1990). In turn, pineal melatonin elicits two distinct, separable effects on the SCN through its receptors, i.e. acute neuronal inhibition and phase shifting (Liu *et al.*, 1997). As shown in the present study melatonin may also act locally via melatonin receptors on pinealocytes.

The pineal gland shows age- and AD-related changes which is reflected by continuously decreasing melatonin levels (Wu&Swaab 2005). The acervuli cerebri or calcium-containing concretions in the pineal gland, which were commonly observed in our series, increase with age, however, there is no clear evidence that pineal calcification affects pineal metabolism (Wu&Swaab 2005). Thus, in the elderly, there are no obvious degenerative changes in the pineal gland (Pardo *et al.*, 1990). Similarly

in our control series, the pineal gland consisted of a compact tissue of pinealocytes with no clear degenerative alterations. On the other hand, the opposite was the case in the AD series: the pineal gland showed a distinct decrease in pinealocytes and their cellular processes indicating cell loss. We have also observed more calcium concretions within the gland. This is in contrast to previous findings reporting no alternation in calcium deposition in the pineal gland in AD (Friedland et al., 1990), nor in pineal weight or pineal total protein content (Wu et al., 2003). Thus, the pineal cells and afferent fibers were found to be clear of AD-related changes, i.e. neurofibrillary tangles, the accumulation of neurofilaments, tau, hyperphosphorylated tau or amyloid deposition (Pardo et al., 1990). However, loss of melatonin rhythmicity has been found to occur already in early AD neuropathology, possibly related to the severe degenerative changes in the SCN (Wu&Swaab 2005), and, in addition, to the dysfunction of pineal noradrenergic regulation and the depletion of pineal serotonin by increased monoamine oxidase A activity (Wu et al., 2003).

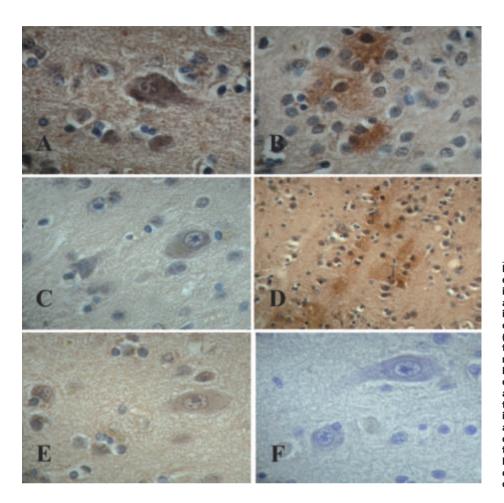

Figure 2. MT₁ and MT₂ in the occipital cortex. immunoreactive pyramidal cell in control case. (B) MT₂ immunoreactive non-pyramidal cells in columnar organisation. (C) Decreased MT1 immunoreactivity in pyramidal and non-pyramidal cells in an AD case. (D) Lower magnification micrograph of the cortex with MT2 immunoreactive cells in columnar organisation. (E) Decreased immunoreactivity in pyramidal and non-pyramidal cells in an AD case. (F) Control section omitting the primary antibody (for MT1). (A-C, E, F) Original magnification x242. (D) Original magnification x60.

The AD pineal glands in our series show obvious degenerative changes which are clearly distinguishable from control cases. Moreover, MT1 and MT2 expression on pinealocytes are severely affected suggesting that parallel to degenerative changes in the pineal gland the melatonin receptor system may be impaired during the disease course. The alterations in receptor expression may be also a consequence of altered melatonin, since changes in pineal melatonin levels have been shown to autoregulate the density of its receptors (Guerrero *et al.*, 2000).

Melatonin binding in the cerebral cortex can be detected very early in the human fetus (Yuan *et al.,* 1991) and several studies have demonstrated the presence of MT₁ mRNA in the human cortex, including the occipital cortex (Mazzucchelli *et al.,* 1999; Uz *et al.,* 2005). Compared to frontal and temporal cortex the level of the MT₁ messenger was highest in the parietal and occipital cortex (Mazzucchelli *et al.,* 1999). In other mammalian species, the relative abundance of mRNA in various cortical regions was found to correspond well with melatonin receptor density in the same areas

(Bittman&Weaver 1990; Stankov et al., 1992). However, direct comparison with expression of the receptor protein could not be performed because of extremely low specific binding obtained in in vitro ligand-binding experiments (Mazzucchelli et al., 1999). The authors consider that this may suggest low expression, or, alternatively, a limited number of specialized neurons may express melatonin receptors in the various cortical regions of the human brain, implying discrete differences in function (Mazzucchelli et al., 1999). Also in our series, not all pyramidal and non-pyramidal cells in the occipital cortex were positive for MT1 or MT2, and, in some sections, melatonin receptor positive cells were found to be organized in columns of a group of cells. Together with previous findings, these results may be indicative for localization of both melatonin receptors in subgroups of cortical cells with a specific function. Indeed, the presence of MT1 proteins has been demonstrated in areas related to dopaminergic behaviours including the prefrontal cortex (Uz et al., 2005).

In the present study both MT₁ and MT₂ were

located on pyramidal and non-pyramidal cortical cells. There is growing evidence that G protein-coupled receptors such as MT1 and MT2 co-localized on the same cell are organized as homo- and heterodimers and this oligomerization may have important consequences for receptor function (Levoye *et al.,* 2006). The formation of MT1 and MT2 homodimers and MT1/MT2 heterodimers occurs at physiological expression levels and the formation of MT1/MT2 heterodimers in native tissues is suggested by the co-expression of MT1 and MT2 in many melatonin-sensitive tissues (Levoye *et al.,* 2006). In line with this observation, our results may indicate co-localization of the two melatonin receptors in human cortical cells.

Both MT1 and MT2 were decreased in AD. We have previously shown that both receptors are impaired in the AD hippocampus (Savaskan *et al.*, 2005, 2002a), a region highly implicated in AD pathology. Whereas MT2 was found to be decreased in AD hippocampus, the expression of MT1 was increased. Therefore, the AD-related alterations in melatonin receptors may be region-specific, with an overall loss of expression in the pineal gland and occipital cortex. In conclusion, both G protein-coupled melatonin receptors MT1 and MT2 are expressed in the pineal gland and occipital cortex on the same cellular structures, and the intensity of both receptors decreases during AD pathology.

References

- Al-Ghoul WM, Herman MD, Dubokovich ML. Melatonin receptor subtype expression in human cerebellum. Neuro Report 1998; 9: 4063-8.
- Bittman EL, Weaver DR. The distribution of melatonin binding sites in neuroendocrine tissues of the ewe. Biol Reprod 1990; 43: 986-93.
- Braak H, Braak E. Neuropathological stageing of Alzheimer-related changes. Acta Neuropathol 1991; 82: 239-59.
- Ekmekcioglu C. Melatonin receptors in humans: biological role and clinical relevance. Biomed Pharmacother 2006; 60: 97-108.
- Friedland RP, Luxenberg JS, Koss E. A quantitative study of intracranial calcification in dementia of the Alzheimer type. Int Psychogeriatr 1990; 2: 36-43.
- Guerrero HY, Gauer F, Schuster C, Pevet P, Masson-Pevet M. Melatonin regulates the mRNA expression of the mt(1) melatonin receptor in the rat Pars tuberalis. Neuroendocrinology 2000; 71: 163-9.
- Levoye A, Jockers R, Ayoub MA, Delagrange P, Savaskan E, Guillaume JL. Are G protein-coupled receptor heterodimers of physiological relevance? Focus on melatonin receptors. Chronobiol Int 2006; 23: 419-26.
- Liu C, Weaver DR, Jin X, Shearman LP, Piesch RL, Gribkoff VK et al. Molecular dissection of two distinct actions of melatonin on the suprachiasmatic circadian clock. Neuron 1997; 19: 91-102.
- Mazzucchelli C, Pannacci M, Nonno R, Lucini V, Fraschini F, Stankov BM. The melatonin receptor in the human brain: cloning experiments and distribution studies. Brain Res Mol Brain Res 1999; 39: 117-26.
- McKhann G, Drachman D, Folstein M, Katzman R, Price D, Stadlan EM. Clinical diagnosis of Alzheimer's disease: report of the NINCDS-ADRDA work group under the auspices of Department of

- Health and Human Services Task Force on Alzheimer's Disease. Neurology 1984; 34: 939-44.
- Nosjean O, Ferro M, Coge F, Beauverger P, Henlin JM, Lefoulon F, et al. Identification of the melatonin-binding site MT3 as the quinone reductase 2. J Biol Chem 2000; 275: 31311-7.
- Oxenkrug GF, Anderson GF, Dragovic L, Blaivas M, Riederer P. Circadian rhythms of human pineal melatonin, related indoles, and beta andrenoreceptors: post-mortem evaluation. J Pineal Res 1990; 9: 1-11.
- Pappolla MA, Chyan Y-J, Poeggeler B, Frangione B, Wilson G, Ghiso J et al. An assessment of the antioxidant and the antiamyloidogenic properties of melatonin: implications for Alzheimer's disease. J Neural Transm 2000; 107: 203-31.
- Pardo CA, Martin LJ, Troncoso JC, Price DL. The human pineal gland in aging and Alzheimer's disease: patterns of cytoskeletal antigen immunoreactivity. Acta Neuropathol (Berl) 1990; 80: 535-40.
- Reiter RJ, Tan DX, Mayo JC, Sainz RM, Leon J, Czarnocki Z. Melatonin as an antioxidant: biochemical mechanisms and pathophysiological implications in humans. Acta Biochim Pol 2003; 50: 1129-46.
- Reiter RJ, Acuna-Castroviejo D, Tan DX, Burkhardt S. Free radical-mediated molecular damage. Mechanisms for the protective actions of melatonin in the central nervous system. Ann N Y Acad Sic 2001; 939: 200-15.
- Reiter RJ.The melatonin rhythm: both clock and a calendar. Experientia 1993; 49: 654-64.
- Reiter RJ. Pineal melatonin: cell biology of its synthesis and of its physiological interactions. Endocr Rev 1991; 12: 151.80.
- Reppert SM, Godson C, Mahle CD, Weaver DR, Slaugenhaupt SA, Gusella JF. Molecular characterization of a second melatonin receptor expressed in human retina and brain: the Mel1b melatonin receptor. Proc Natl Acad Sci USA 1995; 92: 8734-38.
- Savaskan E, Ayoub MA, Ravid R, Angeloni D, Fraschini F, Meier F et al. Reduced hippocampal MT2 melatonin receptor expression in Alzheimer's disease. J Pineal Res 2005; 38: 10-16.
- Savaskan E, Müller-Spahn F, Meier F, Wirz-Justice A, Meyer P. Orexins and their receptors in the human retina. Pathobiology 2004; 71: 211-16
- Savaskan E. Melatonin in aging and neurodegeneration. Curr Alz Res 2002; 56: 482-90.
- Savaskan E, Olivieri G, Meier F, Brydon L, Jockers R, Ravid R et al. Increased melatonin 1a-receptor immunoreactivity in the hippocampus of Alzheimer's disease patients. J Pineal Res 2002a; 32: 59-62.
- Savaskan E, Wirz-Justice A, Olivieri G, Pache M, Kräuchi K, Brydon L et al. Distribution of melatonin MT1 receptor immunoreactivity in human retina. J Histochem Cytochem 2002b; 50: 519-25.
- Savaskan E, Olivieri G, Brydon L, Jockers R, Kräuchi K, Wirz-Justice A et al. Cerebrovascular melatonin MT1-receptor alterations in patients with Alzheimer's disease. Neurosci Lett 2001; 308: 9-12.
- Stankov B, Biella G, Panara C, Lucini V, Capsoni S, Fauteck J et al. Melatonin signal transduction and mechanism of action in the central nervous system: using the rabbit cortex as a model. Endocrinology 1992; 130: 2152-59.
- Stehle JH, von Gall C, Korf H-W. Melatonin: A clock-output, a clock-input. J Neuroendocrinol 2003; 15: 383-89.
- Swaab DF. The human hypothalamus basic and clinical aspects. In: Aminoff MJ, Francois B, Swaab DF, eds. Handbook of Clinical Neurology. Elsevier, Amsterdam, 2003.
- Uz T, Arslan AD, Kurtuncu M, Imbesi M, Akhisaroglu M, Dwiwedi Y et al. The regional and cellular expression profile of the melatonin receptor MT1 in the central dopaminergic system. Brain Res Mol Brain Res 2005: 136: 45-53.
- Vanecek J. Cellular mechanisms of melatonin action. Physiol Rev 1998; 78: 687-721.
- Wu Y-H, Swaab DF. The human pineal gland and melatonin in aging and Alzheimer's disease. J Pineal Res 2005; 38: 145-52.
- Wu Y-H, Feenstra MGP, Zhou J-N, Liu R-Y, Torano JS, Van Kan HJM et al. Molecular changes underlying reduced pineal melatonin levels in Alzheimer disease: alterations in preclinical and clinical stages. J Clin Endocrinol Metab 2003; 88: 5898-906.
- Yuan Ha, Lu Y, Pang SF. Binding characteristics and regional distribution of [125I] iodomelatonin binding sites in the brain of the human fetus. Neurosci Lett 1991; 130: 229-32.